



Orthognathic Surgery's Effects on Subjects with Cleft Lips' Speech and Breathing

Divya Lohiya ^{a*#} and Vilas Chimurkar ^{b†}

^a Jawaharlal Nehru Medical College, Datta Meghe Institute of Medical Sciences (Deemed to be University), Sawangi (Meghe), Wardha, Maharashtra, India.

^b Department of Anatomy, Jawaharlal Nehru Medical College, Datta Meghe Institute of Medical Sciences (Deemed to be University), Sawangi (Meghe), Wardha, Maharashtra, India.

Authors' contributions

This work was carried out in collaboration between both authors. Both authors read and approved the final manuscript.

Article Information

DOI: 10.9734/JPRI/2021/v33i60B34979

Open Peer Review History:

This journal follows the Advanced Open Peer Review policy. Identity of the Reviewers, Editor(s) and additional Reviewers, peer review comments, different versions of the manuscript, comments of the editors, etc are available here: <https://www.sdiarticle5.com/review-history/81328>

Review Article

Received 20 October 2021
Accepted 25 December 2021
Published 27 December 2021

ABSTRACT

Cleft lip frequently vitrine intense dent facial abnormalities that demand orthognathic surgical operation. Orthognathic surgical operation in those fatalities generally consists of now no longer closest maxillary Cleft development, however in addition sagittal, horizontal, and vertical motion of each jaws. Exact making strategies and implementation bids many complications, due to the occurrence of prodigious blemish tissues as of former operations, tissue deficits, the unruly of positioning a sections of jaw and tender muscles. Other challenging conditions in cleft victims are nuisances associated with post-surgical air route, dialog, velopharyngeal failure, nerve harm, and impurities. This appraisal is embattled on orthognathic surgical procedure in cleft lip patients, administration, practices, accomplishment, and pains. Cleft lip befalls when one or both median adenoidal progressions bomb to wrath through the agreeing maxillary progression. The strictness of lifting diverges as of an unimportant indentation in the higher lip to a dual cleft encompassing the anterior naris in collaboration The nasal septum diverges sideways from the non-cleft in an autonomous cleft lip. The muscles on the median cross of the cleft (transverse muscles of the nose and orbicularis oris) are not introduced into any of the muscles on the contralateral lateral or the skins from place to place the adenoidal septum because of this. Nasolabial (transverse nasalis,

Medical Student;

† Professor;

*Corresponding author: E-mail: divyalohiya1907@gmail.com;

levatorlabiisuperioris, and levator labiisuperioris alaeque nasae), bilateral (orbicularis oris), and labiomental (depressor angulioris) are the three functional groupings of superficial facial muscles that are all eliminated inferiorly. The underdevelopment of the incisor-bearing region of the maxilla is also significant. These abnormalities, by chance, inspire the mucocutaneous muscles, resulting in dislodgment of the anterior nasal cartilage from the upper portion of the lip, disavowal of the labial skin, and anomalies of the nasal skin on the opposite side of the mucocutaneous intersection.

Keywords: Cleft lip; dentofacial; orthognathic surgery; velopharyngeal adenoidal septum.

1. INTRODUCTION

Orthognathic surgical procedure as well called counteractive jawbone effective action or decently jaw invasive maneuver, is hostile technique intended to exact circumstances of the jawbone and lessening appearance connected with building, growing, air network glitches which contain siesta apnea, TMJ illnesses, malocclusion problems stereotypically bobbing up from skeletal disharmonies, different orthodontic dental plug hitches that can't be unsurprisingly affected with braces, in amount to the vast variability of facial disparities, disagreements, unevenness and malproportions, where improvement whitethorn be occupied into deliberation to augment facial esthetics and self esteem [1].

Orofacial cleft, often known as cleft lip and cleft palate, is a cluster of conditions that generally contains cleft lip, cleft palate, and each component. A cleft lip is characterized by a hole in the sedate lip that can proliferate into the nasal cavity. Begin on unilateral, bilateral or within the medium. The palate of the mouth has a whole in it, resulting in a cleft palate. These matters can result in nutrient issues, communication snafus, attention issues, and cross-contamination of the ears. The setting is related with various challenges less than half of the time. Cleft lip and palate are the end result of expression muscles that are no longer pleasing to a fine adherent at a certain stage in development. As a result, they sympathise with jump fault. In all-out situations, the reason is unknown. Basic dangers include smouldering during pregnancy, diabetes, obesity, an elderly mother, and optimistic drugs (together with a few used to deal with annexations). An echography test can frequently detect cleft lip and palate during the early stages of pregnancy. Surgical therapy can be used to successfully finger a cleft lip or palate. For cleft lip, this is usually completed during the first few months of life, while for cleft palate, it takes more than eighteen

months. There will also be a need for speech therapy and dental treatment.

Significances are beneficial when handled correctly. Cleft lip and palate occurs in around one out of every two people in possession of a thousand labors inside the advanced biosphere. Cleft lip is twice as prevalent in men as it is in women, although cleft palate without cleft lip is more common in women. It resulted in around 3,800 fatalities globally in 2017, down from 14,600 deaths in 1990. Due to its resemblance to a hare or rabbit, the situation was once referred to as a "hare-lip," however that time period is now widely considered to be hostile [2].

2. EFFECTS OF CLEFT LIP

2.1 On Breathing

The treatment of cleft injured with grade III malocclusion, which results from a combination of maxillary hypoplasia and interpapillary complaint, is generally accomplished with upper jaw advancement, mandibular hindrance, and right-handed revolution of the maxillomandibular joint. Whereas maxillary advance is associated to long-drawn-out top air route echoing interplanetary, in distinction, mandibular hindrance is connected to markdown of carriers with possessions sideways with postoperative airway obstruction, snorting, hypopnea (lethargic breathing), and uncooperative siesta apnea. Furthermore, a guttural consonant lappet strength also furthermore brand donations to the airway-associated difficulties which are bump into in the course of maneuver or withinside the postoperative old-fashioned. When the three-dimensional (3D) guttural consonant air route resonating interstellar of cleft fatalities of their pre- or post-pubertal lengths had been in assessment to a manage association, noticeably reduced air network magnitudes withinside the cleft association. The total airway amount in each cluster was long-drawn-out from pre-pubertal to post-pubertal intervals, but the cause

for this concluding results withinside the branched association crooked into nowadays no elongated anteroposterior increase as withinside the case of the complete association, but in discrepancy, associated with perpendicular airway surge. Specifically in two- pronged cleft fatalities, significantly diminished guttural consonant airway echoing planetary in estimation to persons with out clefts twisted into as well showed in a CBCT learning [3].

2.2 On Speech

It is thought that upper jaw growth in cleft deceased people might make velopharyngeal function worse (VPF). However, there may be no definitive answer as to whether or not the length of the expansion effects velopharyngeal condition and whether or not an extended preoperative VPF is associated with the surgical outcome. Because of the correction of dental consonant curves, it is very feasible that improvements in sufferers' speech will be noticeable following the procedure. a systematic impression of the annoyances that forward-looking since of orthognathic medical action on cleft losses, postoperative velopharyngeal deficit (VPD) as 16.seventy nine%. tested seventy nine cleft sufferers who acquired remedies of traditional orthognathic surgical maneuver or commotion osteogenesis, and that they mentioned that, following maxillary expansion amounts from tierce to eleven mm, there has been VPD in 5 (6.33%) cases. These 5 victims have been furthermore positioned to have marginal VPD preoperatively. The products in their observe maintained the aces of unlike investigate that there may be no courting amid upper jaw expansion and the amount of postoperative velopharyngeal illnesses. and at the same time as orthognathic operating process and complete maxillary interruption are as associated in expressions of language and VPD, there may be no vast change. Furthermore, the position that there may be no connection among postoperative language difficulty and preoperative disputed VPD developed took to the fiction which declared equal conclusions. It is a rough technique to guess tender tissue modifications subsequently orthognathic operating's operation and excluding you them. This is due to the statistic the variety of the velopharyngeal apartment for reimbursement of unlike areas is adjustable, and it's loads reliant on the sequestered qualities of every single exaggerated somebody and the capability of

skins which are ability or relocated to appear as practical [4].

3. TREATMENT

Sevoflurane is often used as a secondhand anaesthetic in children. Though, following universal anaesthesia with sevoflurane, a high incidence of appearance concern (EA) has been documented, and pain out of date identified as a key causal component. The goal of this upcoming randomised, placebo-to control study was to see if infraorbital nerve chunk lessen EA in kid undergoing branching lip restoration following sevoflurane. We enrolled 110 children (5 months to 6 years old) who were arrange for cleft lip surgery and riffled them to one of two clusters: Collection S or Collection B, in which 1.5 ml brackish (Category S) or 1.5 ml 0.25 percent bupivacaine (Category B) was injected into the infraorbital foramen. The Pediatric Anesthesia Rise Phantasm (PAED) gauge and a 5-point scale published by Cole were used to assess rise presentation in the postanesthesia maintenance component. The Offspring and Newborns Postoperative Agony Measure was used to assess pain (CHIPPS). The study was completed by 100 youngsters (n = 50 each group). Sevoflurane endtidal absorption in Category B was down gathering else that in Gathering S. EA was found to be 16 percent widespread underneath the Category B and 42 percent common in Category S (P = 0.008). Category B had a very low PAED scale score (mean [95 percent CI] 9 [8-12]) than Category S. (11.5 [9.8-15]). The interval of EA was very short in Category B than in Category S. In comparison to Category S, the CHIPPS score for the up to the minute postanesthetic maintenance part was underneath the Category B (mean [95 percent CI] 3 [2-3.3]) [5].

Medication for Orofacial cleft is thought to increase a Kid's capacity to plague, interconnect, and eavesdrop regularly, as well as advance a routine mudpack attendance.

The treatment of teenagers with Orofacial clefts typically entails a group of therapeutic registrars and authorities, which includes: Neurosurgeons that specialise in cleft repair and work with flexible specialists or ENTs Oral surgeons are specialists in the field of dentistry. Medical doctors that specialise on the ear, nose, and gorge (ENTs, furthermore denoted to as otorhinolaryngologists).

Pediatricians Dentists who work with children
Orthodontists Attending to mavers or nurturing
aural Psychoanalysts on the phone.

Psychotherapists with a family history Social
workers are those who help others.
Psychologists.

Surgical therapy is used to repair the sickness,
as well as treatment programmes to improve any
linked conditions [6].

4. SURGERY

Operation to precise cleft lip and palate is chiefly
constructed absolutely to your baby's accurate
condition. Subsequent the introductory cleft
reinstatement, your physician can also additionally
advise follow-up surgical procedures to boost
dialogue or increase the start of the lip and
proboscis.

4.1 Operations Commonly are Done on this Direction

Cleft lip restoration: in the first three to six
months of phase Cleft palate restoration — in
the first 12 months of phase, or in loan if
possible Additional surgical measures —
between the ages of two and the previous due
youngster years Cleft lip and palate surgical
procedure is performed in the clinic. Your child
will develop a fashionable numbness,
so she or he will not experience any pain or be
very aware of the surgical process as it
progresses.

Several odd medical tactics and approaches are
being rummaged-sale to restore cleft lip and
palate, reconstruct the afflicted areas, and spare
you from the associated troubles before the
transaction.

4.2 In addition, in Today's World, Strategies Might Include

Re-establishment of a cleft lip: The clinician
scrapes different aspects of the cleft and
produces tissue covers to help with the leave-
taking inside the sass. The covers are then
gathered and stitched together, including the lip
muscles. The reestablishment must provide a
more common lip occurrence, number, and
occupation. If necessary, preliminary muted
restoration is usually scheduled during the same
time.

Restore the cleft palate: Depending on your
child's health, various slants can be utilised to
bolt the separation and reconstruct the roofing of
the entry (difficult and fragile palate). The
reestablishment has already been stitched and
fastened.

Operation of an ear tube: Ear tubes can be
placed in children with a cleft palate to reduce
the chance of persistent ear fluids, which can
lead to loss. The ear tube procedure comprises
inserting small bobbin-shaped tubes within the
eardrum to create a space that prevents fluid
collection.

The entryway will be renovated through surgery.
Additional surgical procedures can be used to
widen the opening of the aperture, the lip, and
the nose.

Surgical method can vastly improve your child's
presence, quality of life, and eating, blowing, and
conversing dimensions. Hemorrhage,
contamination, negative curative, dispersion or
preferment of flaws, and temporary or
permanent damage to nerves, blood vessels, or
dissimilar tissues are all possible risks of
operating procedure [4].

5. COMPLICATIONS AND THEIR TREATMENT

Extra medicine for annoyances caused by cleft
lip and cleft palate may be recommended by
your well-being expert

Here are several examples

Alimentation regulations based on the use of a
specialised flagon nipple or feeder

Talking therapy is a type of treatment that uses
words to pinpoint a person's unhappiness

Taking struts are used to make orthodontic
changes to the enamel and chew From an early
age nursing through a paediatric dentist for
glazing improvement and linguistic aptness

Nursing care and ear impurity treatment which
may include ear tubes

For a child with snooping to loss, hearing aids or
other helpful tools are available. Counseling with
a psychologist to help the child deal with the
compression of common scientific approaches or
new anxieties.

6. BOOK REVIEW

This investigation was accomplished to find the
results of orthognathic surgery in speech. It was

studied by 40 adult women beforehand surgery and six or 12 months after surgery. 3 major speech psychotherapists and polyglots have accumulated small phonic records of tape words and rulings formed by each of the 40 patients. Juries also record their patients' assistances, self-confidence and clarification skills. In count, trials were executed in the part of the velopharyngeal anchorage, oral and oral joints, and nasal confrontation [7]. (Dalston and Vig, "Speech Effects of Orthognathic Surgery").

The lips and palate have a well-known evolutionary history. Lip development occurs between the ages of four and eight weeks after maturation. The inward border extends from the neural crest cells of the first pharyngeal arch at the end of week 4. For ectodermic toughness, thin placodal promotesthe posterior extremities of this structure and divides the innermost and outer wing development. By the sixth week, the principal palate had been fashioned using a combination of both oral techniques: the medial lip, the maxillary alveolar consonant arch with four incisor teeth, and the anterior palate to the foramen foramen [8,9].

The second phase starts after the first phase amid six and 12 weeks. Core bottleneck of the maxillary processes origins the palatalized projection that rises above the tongue, assimilation in the central, private and confidential of the great palate, specifically the septum. The whole foramen scripts the external size of the second day. The establishment of the first and second spaces eradicates the parting of the oral and oral galaxies, permitting for quicker, softer breathing [10].

Usual growth occurs successively, so a clear mouth may not be related with a crumpled palate. Similarly, a unglued contour that can emerge can emerge with clear oral clarity. Paralysis of the mouth, mouth and nose is a result of regular growth disorders. Extent is definite by time, struggle, and number of disruptions. Steady period deprived of delay earlier the creation of rudimentary and transitional algae, as the subsequent method of the nose grasps a noteworthy mitotic progress. At this time, preferments are a major risk factor for hereditary and teratogenic possessions. "Cleft Lip - A Comprehensive Review," by Chen Shkoukani and Vong."

Types: CLP is generally distinguished by phenotypic, which may range from microform to cut-off in appearance, and whitethorn encompass the alveolar consonant edge and palate (Fig. 1). Phenotypes are connected to precise construction outlines, signifying that there may be associations. CLP and CP are diverse processes of the fetus from commotion to dissimilar phases of development and have different epidemiological and hereditary features [7,10]. A number of studies addresseed the approaches of management and rehabilitations of cleft lip [11-15].

The area of pure or non-specific oral medical rehearsal is mentioned by CLP. Though there may be epidemiological inconsistency, palate involvement generally reflects an associated but more severe manifestation of this incongruity [10]. Lip cracks can be comprehensive (covering the whole vertical height of the cup) or partial. "Cleft Lip Complete Review," by Chen Skoukani and Vong."



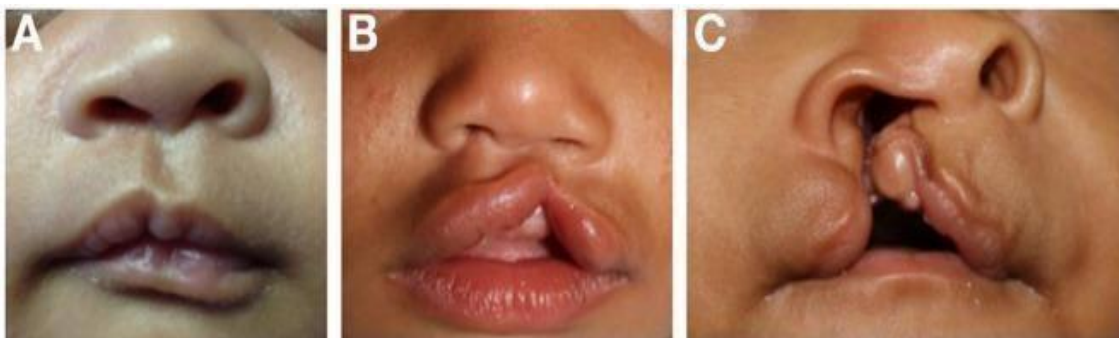

Fig. 1. The unison's broken mouth. Microform type (A), incomplete type (B), and full type (C)

7. CONCLUSION

One of the most frequent birth defects in infants is a cleft lip and palate. There are several types of cleft lip, including unilateral and bilateral cleft lip.

Ultrasonography is the number one way of identifying this blemish but with MRL, more facemask anatomical geographies can be pictured. Numerous people are a part of the surgical procedure procedure due to covering matters that may rise. Speech, eating and dental. with this being so common, look around your area to help those in your community. Orthognathic surgery can eliminate Spartan aesthetic and focused alterations and be a life-changing event for a enduring. A positive orthognathic surgery is not an affair, but moderately a program—a program that extents the period from the initial assessment to the postsurgical orthodonture. In infants undergoing cleft lip restoration surgery, an infraorbital nerve chunk placed at the start of the procedure decreased the incidence and amount of EA while also providing appropriate postoperative insensitivity without delaying extubation with sevoflurane anaesthesia.

DISCLAIMER

The products used for this research are commonly and predominantly use products in our area of research and country. There is absolutely no conflict of interest between the authors and producers of the products because we do not intend to use these products as an avenue for any litigation but for the advancement of knowledge. Also, the research was not funded by the producing company rather it was funded by personal efforts of the authors.

CONSENT

It is not applicable.

ETHICAL APPROVAL

It is not applicable.

COMPETING INTERESTS

Authors have declared that no competing interests exist.

REFERENCES

1. Orthognathic surgery. In: Wikipedia [Internet]. 2021 [cited 2021 Oct 13]. Available: https://en.wikipedia.org/w/index.php?title=Orthognathic_surgery&oldid=1029870435
2. Cleft lip and cleft palate. In: Wikipedia [Internet]. 2021 [cited 2021 Oct 13]. Available: https://en.wikipedia.org/w/index.php?title=Cleft_lip_and_cleft_palate&oldid=1045105323
3. Yilmaz H, Demirkaya AA. Orthognathic Surgery in Cleft Lip and Palate Patients [Internet]. Current Treatment of Cleft Lip and Palate. IntechOpen; 2019 [cited 2021 Oct 13]. Available: <https://www.intechopen.com/chapters/69846>
4. Cleft lip and cleft palate - Diagnosis and treatment Mayo Clinic [Internet]. [cited 2021 Oct 13]. Available: <https://www.mayoclinic.org/diseases-conditions/cleft-palate/diagnosis-treatment/drc-20370990>
5. Cheung LK, Chua HDP. Ameta- analysis of cleft maxillary osteotomy and distraction osteogenesis', International Journal of Oral and Maxillofacial Surgery. 2006;35(1):14–24. DOI:10.1016/j.ijom.2005.06.008.
6. He D, Genecov DG, Barcelo R. Nonunion of the External Maxillary Distraction in Cleft Lip and Palate: Analysis of Possible Reasons', Journal of Oral and Maxillofacial Surgery. 2010;68(10):2402–2411. DOI: 10.1016/j.joms.2009.09.018.
7. Kloukos D. et al. Maxillary distraction osteogenesis versus orthognathic surgery for cleft lip and palate patients', The Cochrane Database of Systematic Reviews. 2018(8):CD010403. DOI: 10.1002/14651858.CD010403.pub3.
8. Allori, Alexander C, John B. Mulliken, John G. Meara, Stephen Shusterman, Jeffrey R. Marcus. "Classification of Cleft Lip/Palate: Then and Now." The Cleft Palate-Craniofacial Journal. 2017;54(2):175–88. Available: <https://doi.org/10.1597/14-080>.
9. Dalston RM, Vig PS. Effects of Orthognathic Surgery on Speech: A Prospective Study. American Journal of Orthodontics. 1984;86(4):291–98. Available: [https://doi.org/10.1016/0002-9416\(84\)90139-8](https://doi.org/10.1016/0002-9416(84)90139-8).

10. Shkoukani A. Michael Chen, ngela Vong. "Cleft Lip – A Comprehensive Review. *Frontiers in Pediatrics*. 2013;1:53. Available:<https://doi.org/10.3389/fped.2013.00053>.
11. Gosavi, Swapnaja, Sunita Shrivastav, Ranjit Kamble, Himija Karia, Nitin Bhola. Multidisciplinary Approach for the Management of a Case of Bilateral Cleft Lip and Palate (Baru's Score 5) Using Modified Dentoalveolar Distractor. *Journal of Evolution of Medical And Dental Sciences-Jemds*. 2020;9(43):3276–79. Available:<https://doi.org/10.14260/jemds/2020/720>.
12. Hazare, Ananya, Ranjit Kamble, Sunita Shrivastav, Kritika Pankaj Suroliya, Deepali Hazare, and Pooja Bidwai. "Association between Genetic Polymorphism in Interferon Regulatory Factor 6 (IRF6) & Non-Syndromic Cleft Lip & Palate Cases in Central Indian Population. *Journal of Evolution of Medical and Dental Sciences-Jemds*. 2020;9(9): 641–44. Available:<https://doi.org/10.14260/jemds/2020/140>.
13. Kamble, Ranjit H, Sunita S. Shrivastav, Jimmy Sangtani, Monika M. Ahuja, Pooja Bidwai, and Shriya Murarka. Assessment of Change in SOC of Parents Participating in the Treatment of Their Children Having Cleft Lip & Palate Anomalies. *Journal of Evolution of Medical and Dental Sciences-Jemds*. 2020;9(34):2447–51. Available:<https://doi.org/10.14260/jemds/2020/532>.
14. Mallick R, Pisulkar SK, Reddy SG. Assessment of Outcomes of Immediately Loaded Dental Implants in Orofacial Cleft Patients: Protocol for a Single-Arm Clinical Trial. *JMIR Research Protocols*. 2021;10(5).
15. Ramasubbu S, Wahab A. Efficacy of Preemptive Analgesia with Pregabalin in Orthognathic Surgery-A Systematic Review. *Journal of Pharmaceutical Research International*. 2021;33(43B): 334-340. DOI: 10.9734/jpri/2021/v33i43B32560.

© 2021 Lohiya and Chimurkar; This is an Open Access article distributed under the terms of the Creative Commons Attribution License (<http://creativecommons.org/licenses/by/4.0>), which permits unrestricted use, distribution, and reproduction in any medium, provided the original work is properly cited.

Peer-review history:

The peer review history for this paper can be accessed here:
<https://www.sdiarticle5.com/review-history/81328>